## Case Report

# Isolated hemosiderosis of liver in an infant with hypertrophic cardiomyopathy

#### Niranjan Biswal, Muhabilasha Jailani, Femitha Pournima, Theresa Sylvia Mary<sup>1</sup>, Sajini Jacob<sup>1</sup>

Departments of Pediatrics and 'Pathology, Jawaharlal Institute of Postgraduate Medical Education and Research, Pondicherry, India

## Abstract

Cardiomyopathy in newborn period is very rare. Cardiomyopathy with hepatic involvement causes early death. We report a case of isolated hepatic hemosiderosis with associated hypertrophic cardiomyopathy (HCM) without any evidence of cardiac hemosiderosis in a 50-day-old infant who had been symptomatic since birth.

Key words: Hepatic hemosiderosis, hypertrophic cardiomyopathy, isolated hepatic hemosiderosis

Received: 28th October, 2013; Revised: 30th November, 2013; Accepted: 10th December, 2013

## INTRODUCTION

Cardiomyopathy refers to diseases of the heart muscle associated with varying degree of cardiac dysfunction. World Health Organization (WHO) has defined cardiomyopathies as "heart muscle diseases of unknown cause", to distinguish cardiomyopathy from cardiac dysfunction due to hypertension, ischemic heart disease, or valvular disease which are mostly secondary to problems of metabolism.<sup>[1]</sup> The estimated incidence of pediatric cardiomyopathy in two large regions of the United States, that is, New England and the central southwest region (Texas, Oklahoma, and Arkansas) of the United States (1996 and 1999) was 1.13 cases per 100,000 children.<sup>[2]</sup>

We report a case of hypertrophic cardiomyopathy (HCM) in an infant with isolated hepatic hemosiderosis.

## CASE REPORT

A 50-day-old male presented with incessant cry and respiratory distress. Blood pressure was 90/50 mmHg, heart rate 178/min,

Access this article online	
Quick Response Code:	
	Website: www.ijcep.org
	<b>DOI:</b> 10.4103/2348-8093.129751

and respiratory rate - 60/min. He had normal heart sounds and grade III systolic murmur over precordium. Liver was palpable 5 cm and spleen 2 cm below costal margin. Musculoskeletal, neurological, and dermatological system examination was unremarkable.

He was the second baby born to third degree consanguineous parents and was antenatally diagnosed to have HCM by ultrasonography. He was a term baby and required oxygen for few hours after a normal delivery. He had a systolic murmur on the precordium without any signs of congestive cardiac failure. Later, he was discharged on day 8 of life after collecting a blood sample to determine alpha acid glucosidase level. He was not on regular follow-up and this time he was readmitted at 50<sup>th</sup> of life in a sick condition. The first male baby was born preterm and died in a hospital at 3 months of age due to acute respiratory distress without fever or seizure (cause not known).

Thyroid function test, hematological parameters, renal function tests, and serum electrolytes (Na<sup>+</sup>, K<sup>+</sup>, Ca<sup>++</sup>) were normal and blood culture was sterile. Echocardiogram (ECG) demonstrated sinus tachycardia, normal PR interval, deep Q in Lead II, III, and aVF (6 mm). Chest radiograph showed cardiothoracic ratio of 92% and prominent bronchovascular markings. Two-dimensional (2D) ECG revealed left ventricular hypertrophy (LVH) with asymmetry, right ventricular hypertrophy (RVH), 5 mm patent foramen ovale (PFO) with right to left shunt, left ventricular outflow tract (LVOT) gradient. His serum troponin T level was within normal limits. Acid alpha-glucosidase activity in lymphocytes with

Address for correspondence: Dr. Niranjan Biswal, Department of Pediatrics, Jawaharlal Institute of Postgraduate Medical Education and Research, Pondicherry - 605 006, India. E-mail: drnbiswal@yahoo.com

acarbose as inhibition was normal. He did not respond to resuscitation and expired after 18 h.

Postmortem liver tissue showed dark brown granular coarse pigments within hepatocytes [Figure 1a]. Perl's stain for iron was positive [Figure 1b]. This showed hepatic hemosiderosis with no evidence of storage disease. Myocardium showed hypertrophy of myofibrils with mild disarray, interstitial fibrosis without any vacuolization in fibers [Figure 2]. Perl's stain for iron was negative. Histopathological images (HPI) of liver and heart are shown in Figures 1 and 2.

## DISCUSSION

HCM may be idiopathic or secondary to critical aortic stenosis, coarctation of aorta, inborn error of metabolism, that is, glycogen storage disease, mucopolysacharidosis (MPS).<sup>[2]</sup>

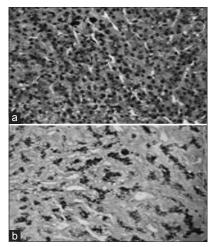

**Figure 1:** (a) Histopathological images (HPI) of liver showing dark brown granular coarse pigments within hepatocytes and Kupffer cells. (b) Pearls stain shows prussian blue staining of the hemosiderin granules

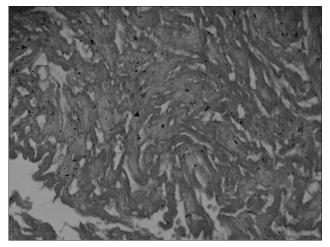

Figure 2: HPI of heart showing hypertrophy of myofibrils with mild disarray and interstitial fibrosis

Histologically idiopathic HCM shows varying degrees of myocardial fibrosis with electron microscopic evidence of disarray of myofibrils and myofilaments.<sup>[3]</sup>

Transient HCM is due to maternal diabetes and antenatal or postnatal exposure to steroids.<sup>[4]</sup> Normal level of alpha acid glucosidase enzyme in this case ruled out storage disorder (glycogen storage disease type II (GSDII)). HCM is typically an isolated cardiac lesion in newborn.

Without any cardiac deposits of iron or histopathological evidence of liver cell failure makes neonatal hemochromatosis unlikely.<sup>[5]</sup> Normal serum troponin levels reasonably ruled out myocarditis. Rare conditions like aceruloplasminemia and atransferrinemia may cause hepatic hemosiderosis. Familial or primary HCM is the most common genetic cardiovascular disorder, occurring in  $\approx 1/500$  individuals.<sup>[6]</sup> In this case, it is most likely a familial HCM as the elder sibling had similar respiratory distress leading to death. To date, isolated hepatic hemosiderosis in newborn has not been reported.

Though iron overload cardiomyopathy/iron overload conditions (both hemochromatosis and hemosiderosis) involve almost all the visceras in advanced stage of the disease, this was surprisingly not so in this case. The heart of this child had no evidence of excessive iron deposit either in myocyte or in interstitium. HCM is not usually associated with hemosiderosis. Rather hemosiderosis is associated with dilated cardiomyopathy.

Three genetic defects account for most cases of HCM, that is, beta major histocompatibility complexes (MHC), myosin-binding protein C, and troponin T genes. Ninety percent of beta MHC gene defect will demonstrate left ventricular hypertrophy.<sup>[7]</sup> Prenatal molecular diagnosis of HCM is possible. Tissue Doppler derived early transmitral left ventricular filling velocity (E/septalEa) ratio predicts adverse outcomes (death, cardiac arrest, and ventricular tachycardia).<sup>[8]</sup> ECG evidence of Q wave >3 mm deep and/ or >0.04 s in at least two leads other than aVR is sensitive and specific in identifying cases for a positive diagnosis on genotyping.<sup>[9]</sup> Magnetic resonance imaging (MRI) is becoming increasingly popular in evaluation of HCM. Disopyramide, alone or with a beta-blocker is useful in treatment of LVOT obstruction.<sup>[3]</sup> Surgical myectomy is a standard therapy for LVOT obstruction refractory to medical therapy.

Advances in precision of noninvasive assessment leads to safe and effective therapies to control the progression of HCM and prevents death. In conditions with iron overload, early diagnosis and chelation of excess iron may delay and prevent multiorgan failure and prolong life. Standard treatment currently includes dietary management,

6.

phlebotomy, and chelating agents aimed at keeping a target serum ferritin below 20 ng/ml.<sup>[10]</sup>

#### REFERENCES

- 1. Report of the WHO/ISFC task force on the definition and classification of cardiomyopathies. Br Heart J 1980;44:672-3.
- Lipshultz SE, Sleeper LA, Towbin JA, Lowe AM, Orav EJ, Cox GF, *et al.* The incidence of pediatric cardiomyopathy in two regions of the United States. N Engl J Med 2003;348:1647-55.
- 3. Maron BJ, Chaitman BR, Ackerman MJ, Bayés de Luna A, Corrado D, Crosson JE, *et al.* Working Groups of the American Heart Association Committee on Exercise, Cardiac Rehabilitation, and Prevention, Councils on Clinical Cardiology and Cardiovascular Disease in the Young. Recommendations for physical activity and recreational sports participation for young patients with genetic cardiovascular diseases. Circulation 2004;109:2807-16.
- Breitweser JA, Meyer RA, Sperling MA, Tsang RC, Kaplan S. Cardiac septal hypertrophy in hyperinsulinemic infants. J Pediatr 1980;96:535-9.
- 5. Knisely AS, Mieli-Vergani G, Whitington PF. Neonatal

hemochromatosis. Gastroenterol Clin North Am 2003;32:877-89. Elliott P, McKenna WJ. Hypertrophic cardiomyopathy. Lancet 2004;363:1881-91.

- Chung MW, Tsoutsman T, Semsarian C. Hypertrophic cardiomyopathy: From gene defect to clinical disease. Cell Res 2003;13:9-20.
- 8. McMahon CJ, Nagueh SF, Pignatelli RH, Denfield SW, Dreyer WJ, Price JF, *et al.* Characterization of left ventricular diastolic function by tissue doppler imaging and clinical status in children with hypertrophic cardiomyopathy. Circulation 2004;109:1756-62.
- 9. Konno T, Shimizu M, Ino H, Yamaguchi M, Terai H, Uchiyama K, *et al.* Diagnostic value of abnormal Q waves for identification of preclinical carriers of hypertrophic cardiomyopathy based on a molecular genetics diagnosis. Eur Heart J 2004;25:246-51.
- 10. Gujja P, Rosing DR, Tripodi DJ, Shizukuda Y. Iron overload cardiomyopathy: Better Understanding of an increasing disorder. J Am Coll Cardiol 2010;56:1001-12.

**How to cite this article:** Biswal N, Jailani M, Pournima F, Mary TS, Jacob S. Isolated hemosiderosis of liver in an infant with hypertrophic cardiomyopathy. Int J Clin Exp Physiol 2014;1:79-81. **Source of Support:** Nil, **Conflict of Interest:** Nil.

#### New features on the journal's website

#### Optimized content for mobile and hand-held devices

HTML pages have been optimized of mobile and other hand-held devices (such as iPad, Kindle, iPod) for faster browsing speed. Click on **[Mobile Full text]** from Table of Contents page.

This is simple HTML version for faster download on mobiles (if viewed on desktop, it will be automatically redirected to full HTML version)

#### E-Pub for hand-held devices

EPUB is an open e-book standard recommended by 'The International Digital Publishing Forum' which is designed for reflowable content i.e. the text display can be optimized for a particular display device.

Click on [EPub] from Table of Contents page.

There are various e-Pub readers such as for Windows: Digital Editions, OS X: Calibre/Bookworm, iPhone/iPod Touch/iPad: Stanza, and Linux: Calibre/Bookworm.

#### **E-Book for desktop**

One can also see the entire issue as printed here in a 'flip book' version on desktops. Links are available from Current Issue as well as Archives pages. Click on View as eBook

r fi